



Current Acetabulum Fracture Management

Ismail Hadisoebroto Dilogo¹

¹Department of Orthopaedic and Traumatology, Universitas Indonesia, Cipto Mangunkusumo General Hospital, Jakarta, Indonesia

ABSTRACT

The annual incidence of acetabulum fractures is estimated to be 8.1 per 100,000 patients. In young adults, high energy trauma is the primary mechanism, but in the elderly, low energy trauma is the primary mechanism. Comorbidities, poor bone quality, and delayed presentation are all linked to a poor outcome. From diagnosis to treatment, the goal of this study is to describe the required procedures in reaching a satisfactory result.

It is essential to be able to correctly classify acetabular fractures using the Joudet and Letournel classifications, especially when planning definitive therapy. Non-surgical and operative treatment methods are available for acetabulum fractures. All acetabulum fractures that result in hip joint instability and/or incongruity require surgical treatment. Although the prognosis is lower than in younger patients, Open Reduction Internal Fixation remains the mainstay of therapy for most elderly acetabular fractures. Central fracture dislocation of the hip with medial migration of the quadrilateral plate is common in patients with both column, transverse, T-shaped, and anterior column-posterior hemi-transverse fractures. Failure to repair the quadrilateral plate will result in an incongruent hip and a poor outcome since it has a thin medial wall that fractures with less force than the superior weight-bearing portion of the acetabulum.

The goals of postoperative care are to maximize the patient's function, allow a quick return to function, and detect early problems. Complications with acetabulum fractures might occur with any treatment option. Post-traumatic arthritis is the most common complication, followed by deep vein thrombosis, heterotrophic ossification, infection, and iatrogenic sciatic nerve damage.

Keywords: Acetabulum, Acetabulum Fracture, Acetabular Fracture, Quadrilateral Plate Fracture, Management Acetabulum Fracture.

Introduction

The annual incidence of acetabulum fractures is around 8.1 cases per 100,000.¹ Acetabular fractures are most common in two age groups: young patients and the elderly. In young people, high energy trauma (e.g., automobile accidents and sports injuries) and direct or transmitted force resulting in acetabular fractures are the main mechanisms, whereas in the elderly, low energy trauma (e.g., drops or falls) is the predominant mechanism, but treatments are more difficult.^{2,3,4}

Comorbidities are not the sole factor that influences how well an acetabulum fracture recovers. Patient variables, injury factors, and therapy factors are three types of prognostic factors. Age, osteoporosis severity, comorbidities, existence of degenerative joint disease, premorbid activity level, and mental function are all issues to consider. The presence of associated injuries, the degree of intra-articular comminution, articular damage, and the fracture pattern are all injury factors. The management chosen, the management of perioperative problems, and the quality and timeliness of the chosen management are all important treatment variables.

Comorbidities, poor bone quality, and delayed presentation are all linked to poor outcomes, making acetabulum fractures difficult to treat. To avoid unfavorable results, a thorough understanding of acetabulum fractures is required, including definition, anatomy, cause of damage, and proper therapy. From diagnosis to treatment, the goal of this study is to describe the required procedures in reaching a good result.⁴

Anatomy of Acetabulum and Clinical Consideration

In the field of orthopedics, the acetabulum fracture remains a challenge. The sacrum, coccyx, and two innominate bones combine to form the pelvis. The ilium, ischium, and pubis create the innominate bones, which are linked by triradiate cartilage before fusing. The iliac bones articulate with the sacrum via the sacroiliac joint posteriorly, while the two pubic bones articulate anteriorly to form the

pubic symphysis, forming a ring of pelvic bones. The acetabulum is located on the lateral side of each innominate bone and articulates with the femoral head.

The cotyloid fossa, which is the central non-articular part of the acetabulum beneath the acetabular roof, is a critical reference point in the acetabulum. The anterior column and the posterior column are the two columns that make up the pelvis. The ilio-pubic column, also called the anterior column, is a bony strut that runs from the sacroiliac joint to the ipsilateral pubic ramus. The superior ramus pubis, the anterior portion of the acetabulum, the anterior superior and anterior inferior iliac spines, and the anterior iliac crest make up the anterior column. On radiographs, the iliopectineal line approximates the anatomic anterior column. The bony strut stretching from the posterior superior iliac spine to the sciatic tuberosity is known as the posterior columns, or ilio-ischial columns.

The ischiopubic junction from the obturator foramen to the larger sciatic notch, as well as the posterior portion of the acetabulum, make up the posterior column (Figure 1). On radiography, the ilio-ischial line approximates the anatomic posterior column.⁵

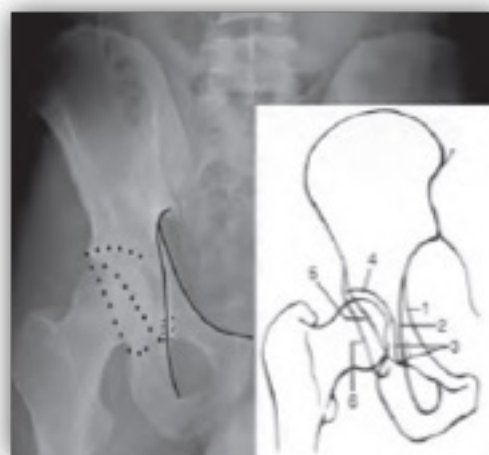

Figure 1. Radiographics lines of the acetabulum on Anteroposterior views. 1, iliopectineal line 2. Ilioischial line 3.teardrop, 4. Acetabular roof, 5. Anterior rim of the acetabulum, 6. Posterior rim of the acetabulum.¹⁷

Acetabular Fracture Classification

Acetabular fractures are classified in a variety of ways, the most common of which is the Judet-Letournel classification. Acetabular fractures are divided into two types in this classification: elementary and associated type fractures (Figure 2).

If the fracture involves a single wall, column, or transverse fracture, it is classified as elementary. This type of fracture is easily remembered by visualizing the acetabulum's basic functioning structure..^{6,7} A two-part fracture is the most basic type of fracture. It is critical to remember that the word "transverse fracture" should only be used to designate a specific diagnostic kind of transverse fracture, not the direction of the transverse fracture line in acetabular fractures. In this class, anterior and posterior column fractures separate the complete column from the intact innominate, whereas anterior and posterior wall fractures merely separate the articular surface portion/s. There are five fundamental types:

1. Fractures of the posterior wall of the acetabulum;
2. Fractures of the posterior column;
3. Fractures of the anterior wall of the acetabulum;
4. Fractures of the anterior column; and
5. Transverse fractures (single fracture lines that transverse anterior and posterior columns).

At least two of the primary patterns above, or an elementary pattern with an additional fracture component, make up Associated Fractures. It is a more complex pattern that includes the following elements:

6. Anterior with posterior hemitransverse;
7. Posterior-column with posterior wall;
8. Transverse with posterior-wall;
9. T-shaped; and
10. Associated Both Column fractures.



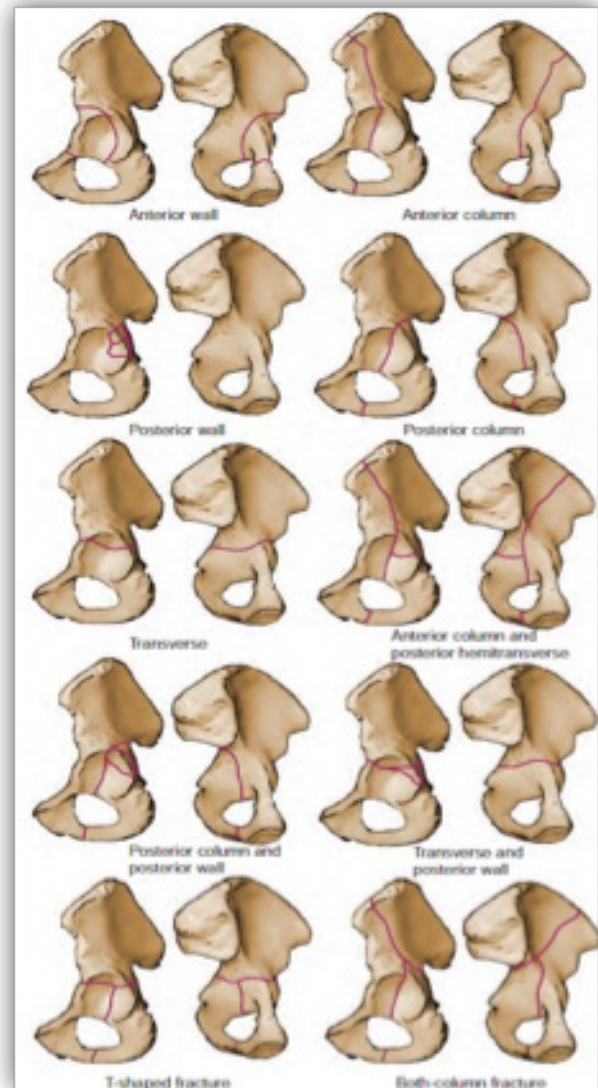

Figure 2. Letournel Acetabulum Fracture Classification¹⁷

Algorithm for Diagnosing Acetabular Fractures

The radiographic evaluation of the antero-posterior pelvis X-ray and two 45° Judet Oblique views are used to classify acetabular fractures in Judet and Letournal classifications. Understanding complex fracture patterns and being able to classify them into one of five primary types or five associated types is a challenging subject to grasp, especially for people who do not evaluate pelvic radiography on a daily basis. The ability to correctly diagnose acetabular fractures is extremely critical, especially in the next phase of determining the fracture's ultimate treatment.

The most challenging fracture patterns to classify, according to previous study, include posterior column/posterior wall fractures, anterior column/posterior hemitransverse fractures, and anterior column fractures. This could be related to the difficulties in detecting whether an ilium or ischial ramus fracture is non-displaced or minimally displaced. For less experienced doctors, computerized tomography (CT)-scan has proven to be useful in diagnosing minimally displaced iliac wing and obturator foramen fractures. Figure 3 illustrates the algorithm.⁸

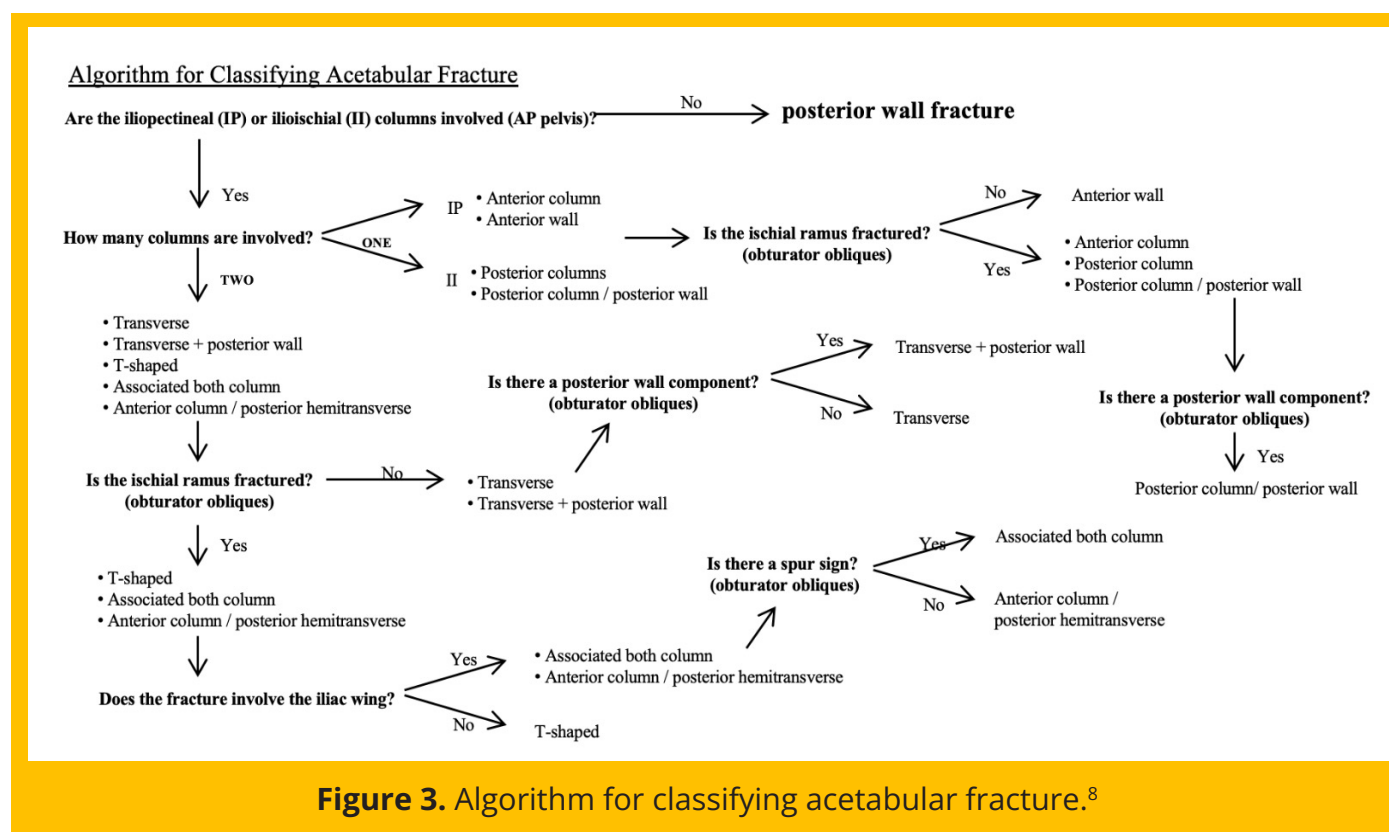

Figure 3. Algorithm for classifying acetabular fracture.⁸

Elementary type Fracture

Anterior wall Fracture

Despite their simple pattern, anterior wall fractures have the worst outcomes. Only 34% of the implants and reductions survived after twenty years, according to Matta et al. The majority of patients who suffer from these fractures are elderly people with severe osteopenia, which explains why.

Not only is reduction difficult to achieve, but this type of fracture is also more likely to lose reduction, especially because it involves the roof of the acetabulum.

As a result, joint failure is more common. The diagnosis was made by adopting the iliopectineal algorithm. line involvement without involvement of the ischial ramus fracture (Figure 4).⁹

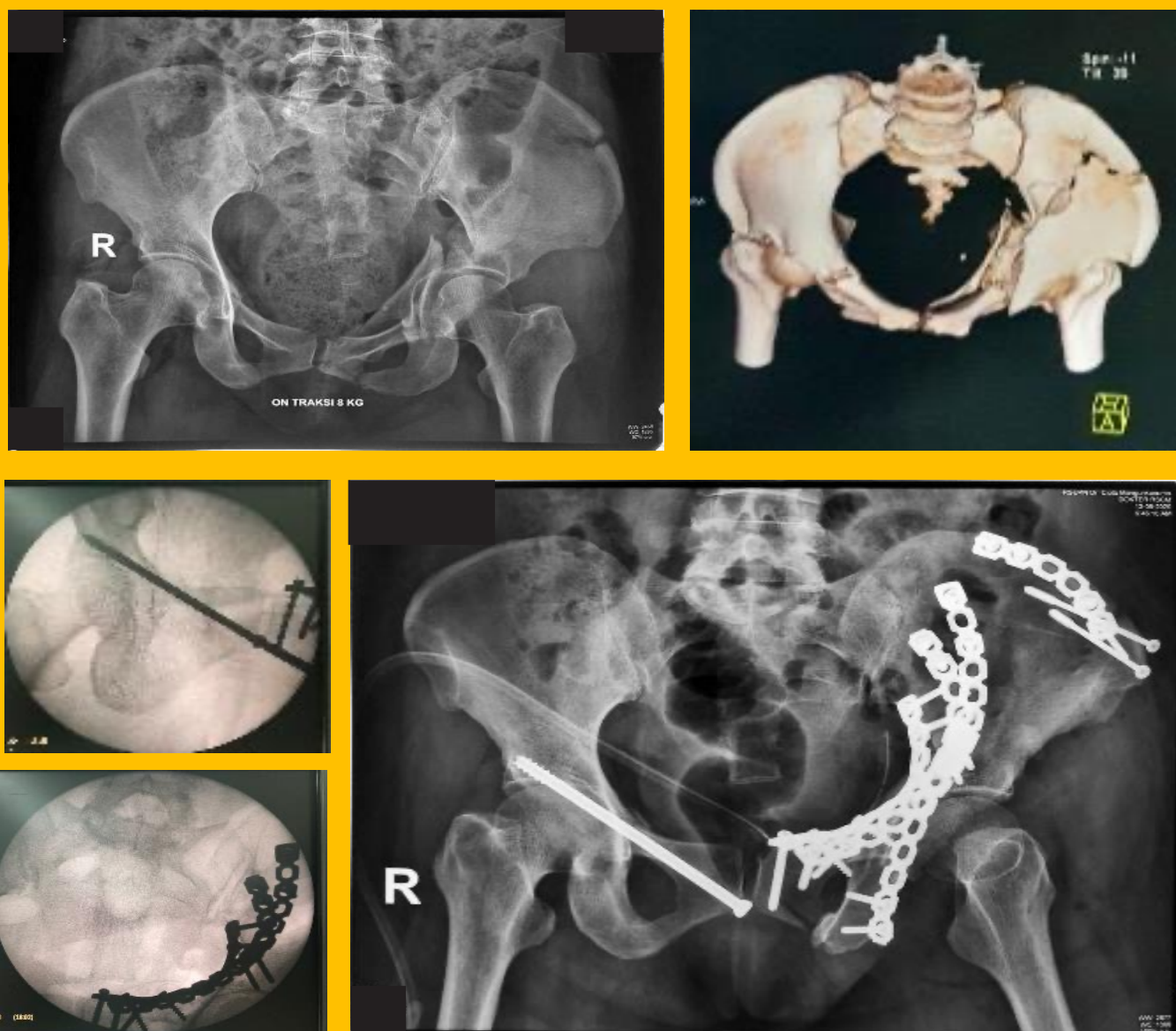

Figure 4. Female, 54 years old hit by a motorbike on left side. She experienced Closed fracture of Pelvic Marvin Tile 2, Young and Burgess LC 2 that consists of Right Acetabular fracture Judet-Letournel elementary anterior wall type, left acetabular fracture Judet Letournel associated both column. After couple days of traction using 8 kg weight, right acetabular was treated with right anterior wall screw and left side was underwent ORIF iliac wing, ORIF intrapelvic, ORIF left pubic, and ORIF posterior column.

Anterior Column Fracture

The iliopectineal line indicating the anterior column is disrupted in anterior acetabular column fractures, which can be seen more clearly in the obturator oblique projection (Figure 5). The occurrence of anterior fractures is generally associated with anterior wall fractures. In such circumstances,

it is critical to reduce the anterior column and accompanying anterior wall. Even a minor shift in the fracture line in the anterior column might cause joint incongruity by interfering with the reduction of the anterior wall.¹⁰

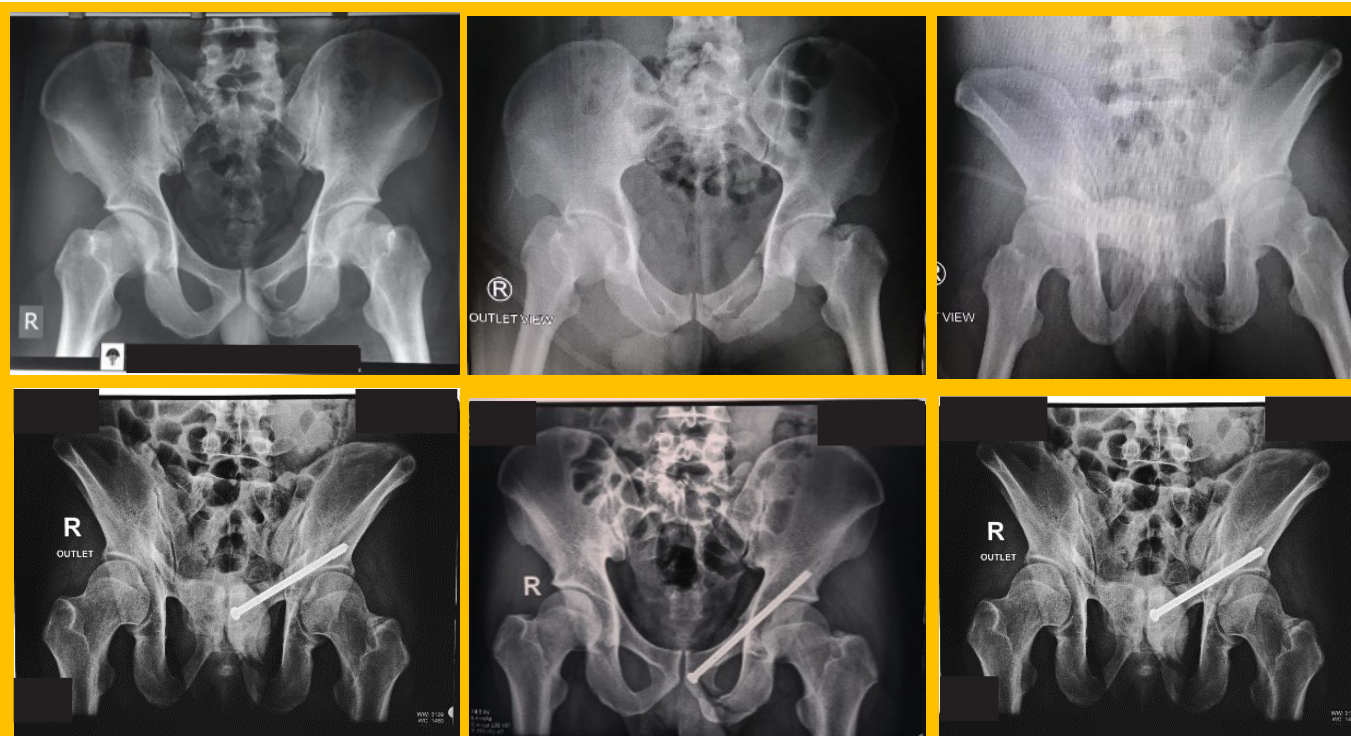

Figure 5. Male, 29 years old fell from 5 m height and landed in sitting position. We can note that ilioischial line was intact while the iliopectineal line was disrupted with involvement of left ischial ramus fracture. Therefore, this was an anterior column acetabular fracture and was treated with cannulated screws

Posterior Wall fractures

As the most prevalent type of acetabular fracture (20-35%), fractures with this pattern are not as simple to treat as they appear. Unlike other acetabulum fractures, this one exclusively affects the posterior section of the posterior column and frequently occurs in conjunction with hip dislocation. Although conservative care is strongly suggested for stable joints with small fragment sizes, unstable stage joints or big posterior wall fragments necessitate Open Reduction and Internal Fixation.

The iliopectineal and ilioschial lines were not disrupted, hence these fractures were detected using an algorithm (Figure 6).

The accuracy of the reduction and avoiding an increase in contact pressure due to steps and gaps are the most critical aspects of the management of posterior wall fractures. The posterior wall fragments' vascularity is frequently disrupted, which leads to femoral head necrosis and resorption.¹¹

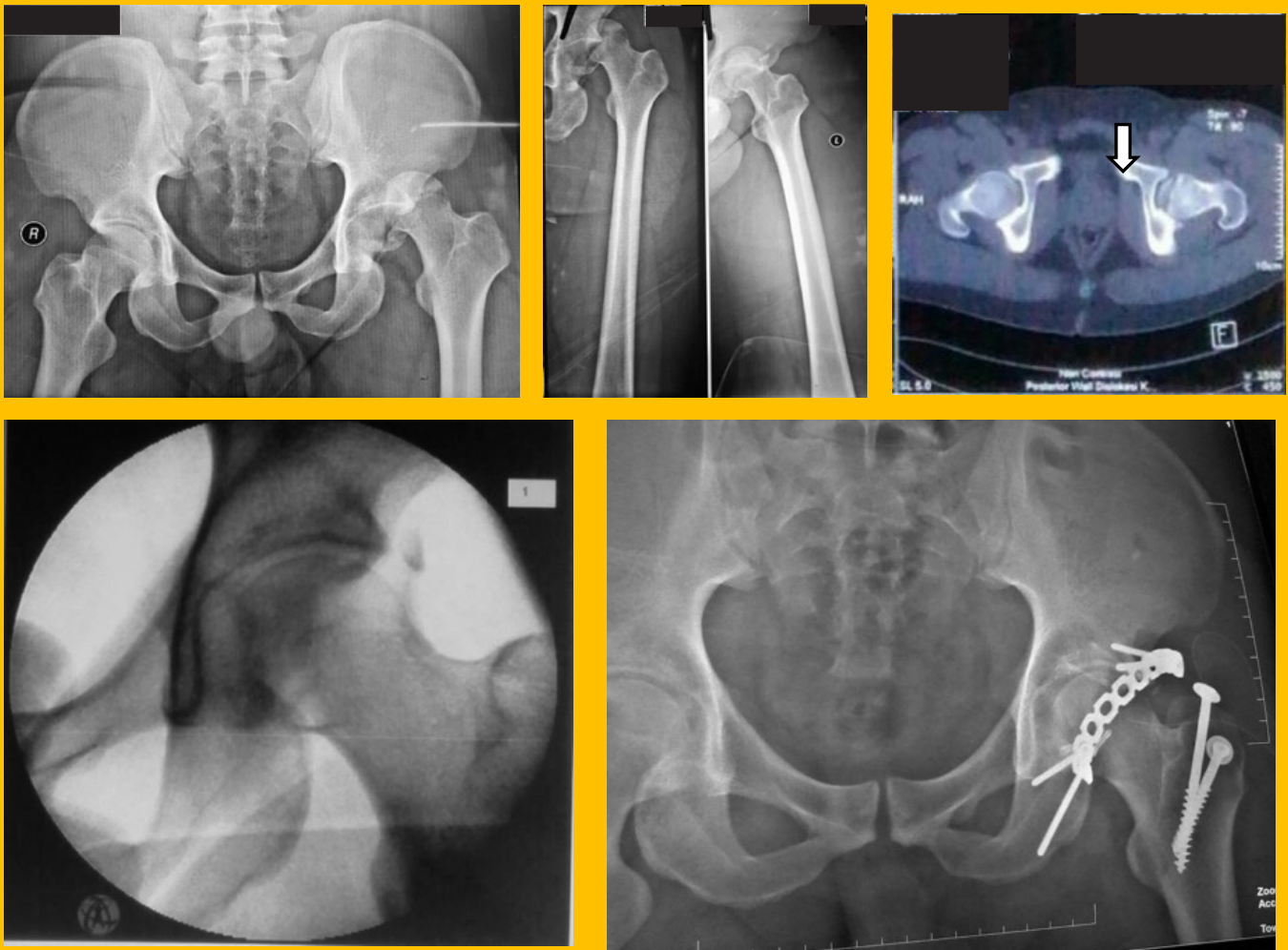

Figure 6. Male, 26 years old with posterior dislocation of left hip and left posterior wall acetabular fracture. As we can note that the ilioischial and iliopectineal line are intact. Closed reduction under anesthesia was performed and it was unstable. Due to dynamic instability & femoral head and posterior wall fracture pipkin type 4, ORIF was performed using 2 herbert screw for femoral head fracture, 2 herbert screw and buttress plate at the posterior wall, and interfragmentary screw for trochanteric osteotomy.

Posterior column

Following a diagnostic algorithm, fractures of the posterior acetabular column can be diagnosed by noticing the disruption of the ilioischial line and fracture of the ischial ramus without any involved posterior wall components. Isolated posterior column fractures are uncommon and usually occur in conjunction with a posterior hip dislocation.

Letournel's study found that out of 492 patients with isolated posterior column fractures, 81.82% had a favorable outcome. The success rate was reduced to 29.4% when the posterior wall was involved. Treatment of the posterior column without surgery is uncommon. It is usually misplaced and necessitates reduction and fixation.^{10,12}

Transverse Fracture

Transverse fractures split the innominate bone into upper iliac and lower ischio-pubic fragments via the acetabulum. Letournel separates transverse fractures into three categories based on fracture locations -

on radiographs: trans-tectal, juxtatectal, and infratectal. The iliopectineal and ilioischial lines are disrupted, but there is no fracture of the ischial ramus and no posterior wall component, therefore transverse fractures can be detected using the algorithm (Figure 7).¹³

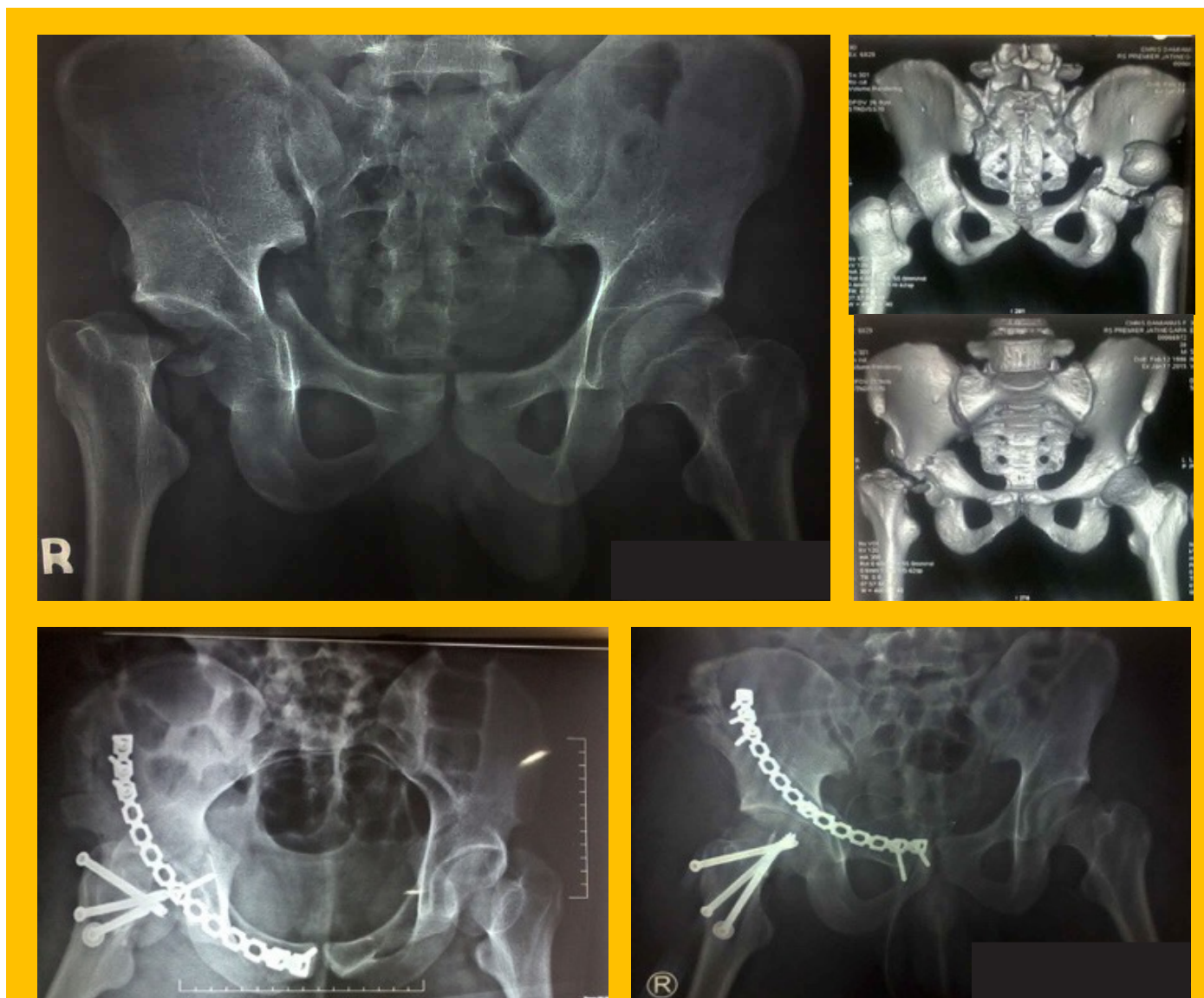

Figure 7. Male, 28 years old, with Transverse type acetabular fracture. As we can note that both the iliopectineal and ilioischial columns were involved without fracture of ischial ramus and no posterior wall component. Patient was treated using iliopectineal plate and screw

T-type Fracture

A T-type fracture is a three-part fracture that appears on the roof of the acetabulum and has a sagittal fracture line. Type T fractures can also extend inferiorly, disrupting the obturator foramen. It is crucial to know the difference between T-type and elementary transverse

because the reduction's complexity will be drastically different. The ichiopubic ramus will be free-floating in a T-type acetabular fracture, making it difficult to reduce this section in addition to the roof acetabulum (Figure 8). As a result, anatomic reduction is critical to attaining the best results.¹⁴

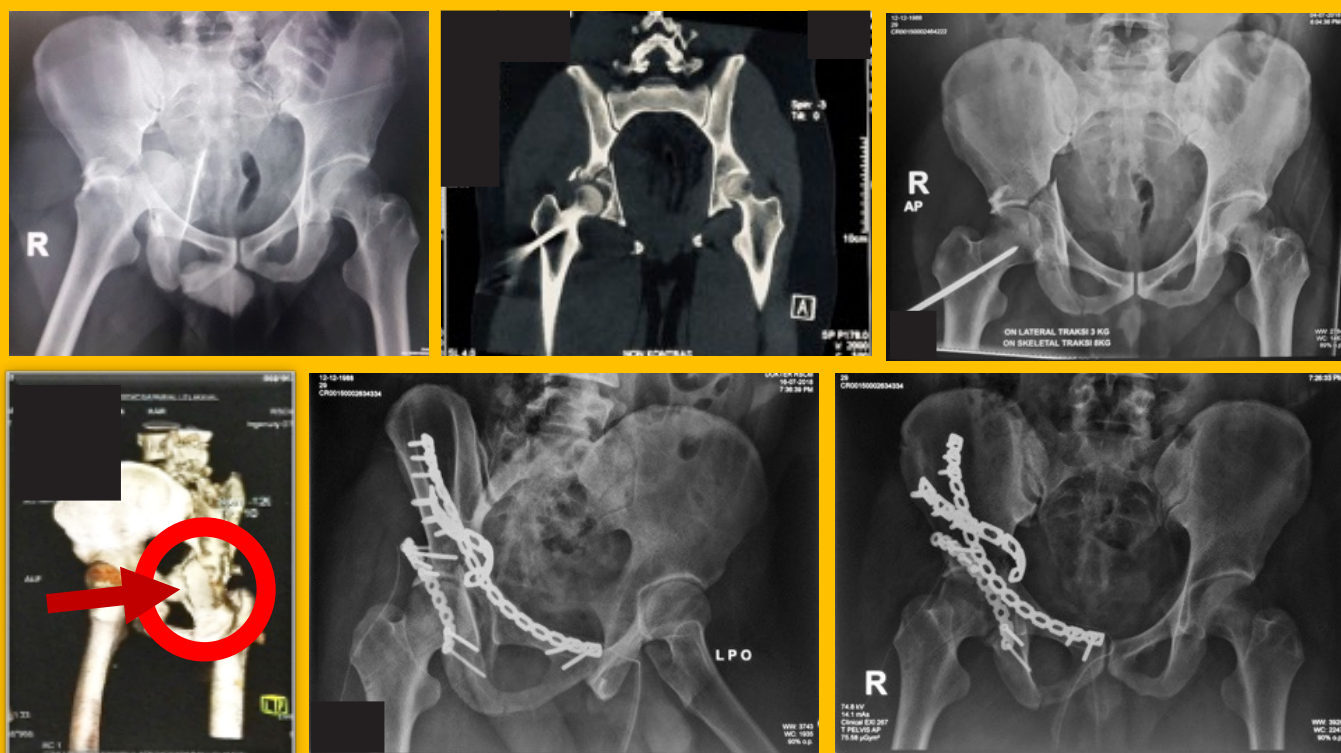

Figure 8. Male, 29 years old after fell from motorcycle on the right side. He experienced closed fracture of right acetabulum Judet-Letournel T shape type with central dislocation of right hip and closed fracture of right inferior pubic rami. After underwent closed reduction and immobilization using lateral traction and distal femoral skeletal traction, patient underwent Open Reduction and Internal Fixation using Intra-pelvic plate and screw, anterior column plate and screw, and posterior column plate and screw

Anterior with Posterior hemitransverse

In the obturator oblique view, an anterior with posterior hemitransverse fracture pattern can be recognized by detecting both a disrupted iliopectineal line and an ilioischial line with fracture of the ischial ramus and iliac

wing fracture with no spur sign (Figure 9). This fracture pattern is more common in the older population and has a similar outcome to both column fractures. Matta et al, found that this form of fracture has an 88% 10-year survival rate.¹⁵

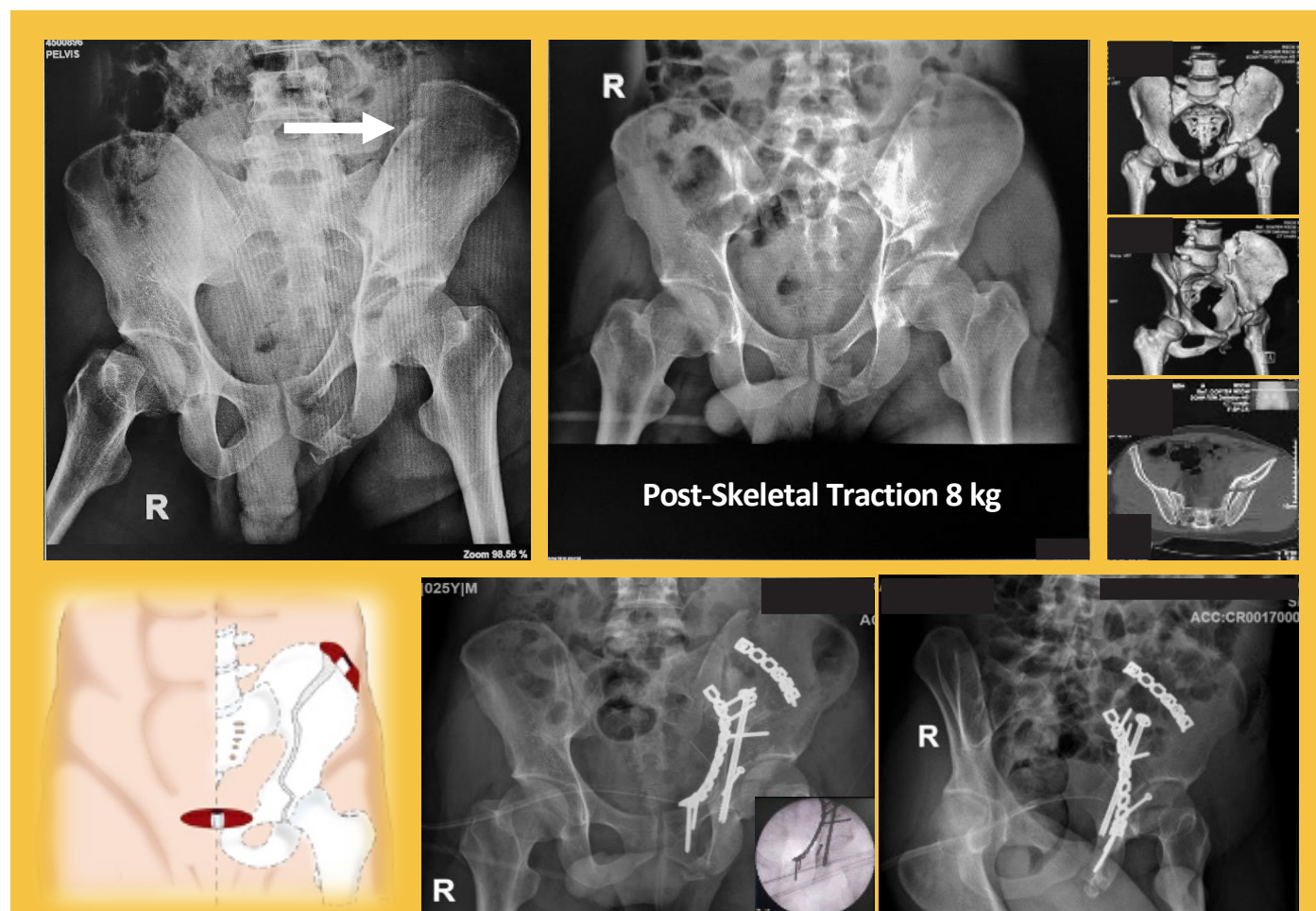

Figure 9. Male, 25 years old after fell from 3 meters height with with Closed Pelvic Fracture Marvin Tile C3 consist of closed left acetabulum fracture Judet Letournell Associated Anterior Column-Posterior Hemi-transverse type, closed fracture of left iliac wing with vertical displacement (White arrow), and closed fracture of left superior and inferior pubic rami. After underwent 8 kg skeletal traction, patient was definitely treated using a modified Stoppa approach with lateral window. Patient was treated from peripheral (pelvic) to articular (acetabular joint). After reduction and internal fixation of left iliac wing, lag screw and intrapelvic (infrapectineal) plating was performed for the anterior column acetabulum. Afterwards, anteroposterior column screw using cannulated screw was inserted via lateral window.

Posterior wall/posterior column

A fracture of the posterior column with posterior wall component is indicated by disruption of the ilioischial line without involvement of the iliopectineal line and fracture of the ischial ramus with involvement of the posterior wall component. This fracture pattern has a substantially worse prognosis than isolated posterior column fractures because of the involvement of the posterior wall.

Transverse Fracture with Posterior Wall Involvement

In up to 20% of all acetabular fractures, associated transverse fractures with posterior wall involvement occur. It is widely agreed that fractures with this pattern should be surgically treated. Prior to reducing the posterior column and posterior wall, the anterior column must be reduced until anatomical reduction is achieved and fixed. The optimum treatment for this sort of anterior column is a cannulated screw, whereas the best treatment for the posterior column is a plate and screw. The anterior column will be more stable if the posterior column is well-fixed (Figure 10).¹⁶

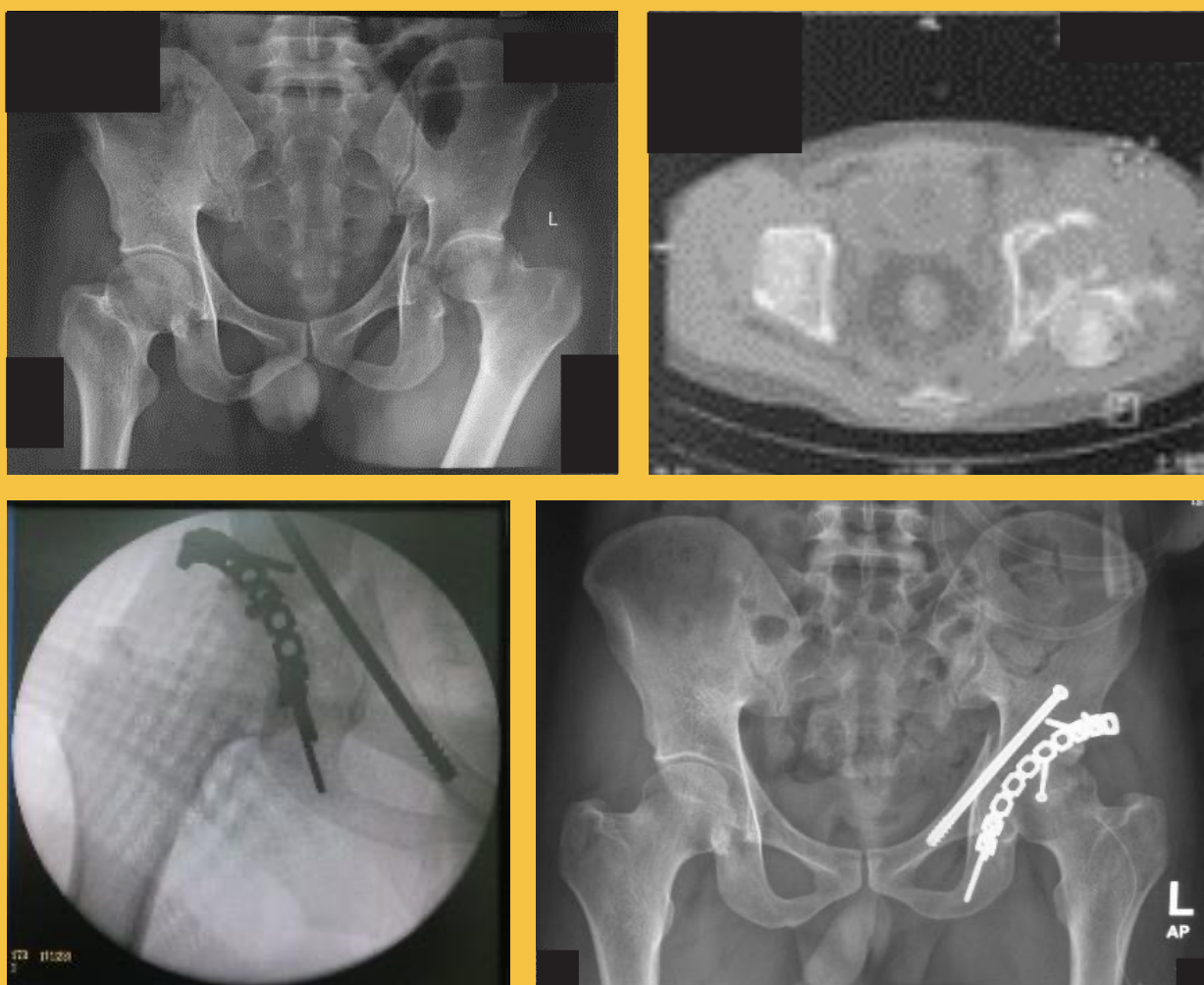

Figure 10. Male, 33 years old after fell down from motorcycle with posterior dislocation of left hip joint and closed fracture of left transverse + Posterior wall acetabulum fracture. As we can see there is a disruption of ilioischial and iliopectineal line and a posterior wall component without any disruption of ischial ramus fracture. Patient was treated using buttress plating with reconstruction plate and cancellous screw with percutaneous screw fixation

Associated both column

The presence of a spur sign and disruption of both the iliopectineal and ilioischial lines, as well as involvement of the ischial ramus fracture and iliac wing, were used to identify both column fractures. This fracture pattern is distinguished from the anterior column-posterior hemitransverse pattern by the spur sign (Figure 11). In this fracture pattern, anatomical reduction is a metric that determines a good clinical result. If two of the -

three criteria (femoral head dislocation, femoral head injury, or damage to the acetabular joint surface) are present, the patient is more likely to have joint degeneration. Secondary surgical congruence occurs when the acetabulum joint fragments follow the femoral head in a supero-medial orientation and retain congruence with the femoral head in this type of fracture. As a result, the roof-arc measurement is erroneous in this fracture pattern. CT scans were found to be more effective in assessing these fractures.

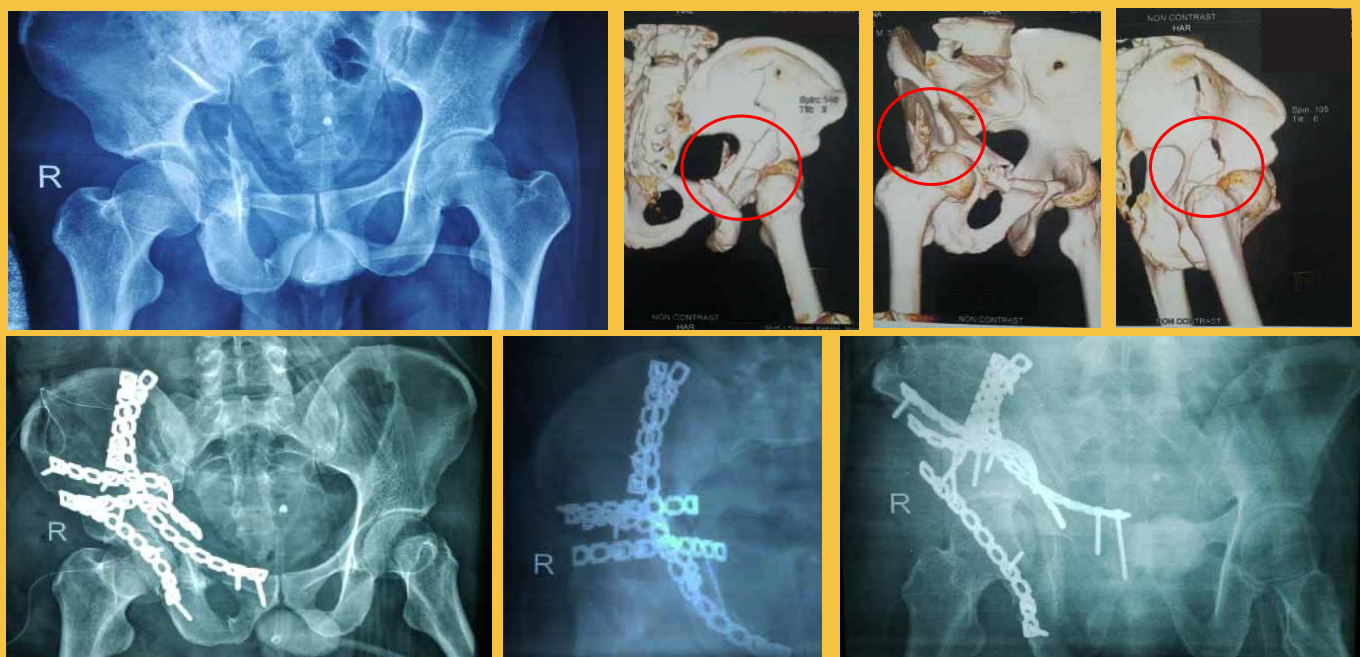

Figure 11. As we noticed, both the iliopectineal and ilioischial columns were disrupted and there was also ischial ramus fracture. We can also see fracture of the iliac wing and a patognomonic spur sign. Therefore, this is an example of associated both column type acetabular fracture.

Non-surgical Treatment

Non-surgical and operative treatment methods are available for acetabulum fractures. Non-operative management can be chosen from the following options (details in Table 1):

- All concentrically reduced acetabulum fractures that do not involve the superior acetabular dome that are stable.

- A minimally displaced fracture (less than 2mm) can nevertheless keep the acetabulum stable and congruent.
- Patients with serious underlying medical conditions that preclude surgical intervention, particularly in the elderly.^{17,18,19}

Table 1. Acetabulum Fractures Non Operative treatment¹⁷

| Indications | Relative Contraindications |
|---|----------------------------|
| Stable nondisplaced fractures | Hip joint instability |
| Stable and congruous minimally displaced | Hip joint incongruity |
| Selected displaced fractures | |
| Intact acetabulum maintains stability and congruity | |
| Low anterior column fractures | |
| Low T-shaped Fractures | |
| Both Column Fractures with secondary congruence | |
| Wall fracture not compromising hip stability | |
| Infirm Patients unable to withstand surgery | |
| Severe osteoporosis | |

If the following conditions are met, an acetabulum fracture is termed stable:

- the displacement in dome <2mm
- the roof arc measurement is:
 - > 45 degrees on medial roof arc;
 - > 25-degree anterior roof arc;
 - > 70 degree on posterior roof arc; and also

10 mm acetabulum articular surface on axial CT superior.²⁰

Column fractures and posterior wall acetabular fractures do not require roof arc measurements. Because there is no undamaged section of the acetabulum to -

measure, neither column fracture can employ roof arc measurements. Instead, in the presence of secondary congruence, defined as congruence between the femoral head and the displaced acetabular articular fragments without skeletal traction, displaced both column fractures of the acetabulum may be considered for non-operative therapy. Roof arc measures are also not applicable to posterior wall fractures. Non-operative treatment for acetabulum wall fractures is only possible if the hip joint is entirely stable. There are no systematic static imaging studies to establish hip stability, however if the posterior wall fracture is greater than 50%, the hip is considered unstable. If the posterior wall is less than 50%, a dynamic stress assessment under anesthesia should be considered, but if in doubt, presume that all of the fractures are unstable.²¹

Surgical Contraindications

Contraindications for surgery include the following^{21,17}:

- Severe systemic disease or secondary multiorgan failure due to polytrauma, systemic infections, or sepsis in the general population.
- Local infection.
- An open wound in the targeted incision site.
- Serious head injury.
- Relative – severe comminution, pre-existing arthrosis, or severe osteoporosis of the bones.

In certain circumstances, surgical intervention may be necessary to allow for a subsequent salvage treatment. Nonoperative treatment involves adequate pain control, physiotherapy, deep vein thrombosis (DVT) prevention, thorough clinical follow-up tests, and radiologic follow-up investigations (weekly).

During follow-up exams, not only late displacement but also morbidity exacerbation due to immobility must be ruled out. As a result of the medical difficulties associated with chronic recumbence, early mobilization is required^{2,3,4,21}. DVT is a serious complication that is likely to occur in the elderly who have undergone non-operative management. About 33% of those who have undergone non-operative management have a poor functional outcome³. Only those patients with operative indications for fracture displacement but a contraindication to surgical intervention should be considered for prolonged traction treatment. Traction should be continued in these situations until the fracture heals sufficiently to allow progressive weight-bearing ambulation, which can take anywhere from 4 to 12 weeks.^{17,21} Recent data, however, suggest that traction should not be utilized to treat acetabulum fractures in the elderly, because capsular ligamentotaxis in the elderly is insufficient to maintain reduction, and deforming forces are often rotational rather than translational. Traction therapy is also

linked to medical issues such as osteomyelitis as a result of prolonged recumbence.^{3,22}

Surgical Treatment

All acetabulum fractures that result in hip joint instability and/or incongruity, regardless of classification type, require surgical treatment. Injuries involving fragments of bone or tissue within the hip joint that cause incongruity necessitate operational repair, as do posterior and anterior wall fractures with hip joint instability. One of the most common indications for open reduction and internal fixation is fracture displacement in the weight-bearing dome, which causes joint incongruity (ORIF). Loss of parallelism between the femoral head and the acetabulum articular surface detected on any of the three radiographic views is also an indication for operational care. Figure 12 shows an algorithm for selecting the best treatment for patients.^{17,19}

Despite the fact that the outcomes of ORIF for acetabulum fractures in the elderly are worse than in younger patients due to osteoporosis and comorbidities, ORIF is still the standard of therapy for most elderly fractures.^{2,3} Total hip arthroplasty or percutaneous fixation should be explored if non-operative therapy is not an option. Anatomic acetabulum reduction achieved and sustained through healing, retained femoral head, and lack of perioperative problems are all predictors of good functional results in young and old patients. Furthermore, the timing of surgery has been found to be critical in achieving positive results. This is attributable to anatomical reductions in callus, organizing hematoma, and granulation tissues.^{20,22}

There have been no particular rules for determining which patients would be most suited for surgery other than ORIF, hence the decision has been highly subjective. There are some indicators that can predict the necessity for a total hip arthroplast early on. (1) anterior dislocation, (2) femoral head cartilage lesion, (3) posterior wall involvement, (4) marginal impaction, (5) marginal impaction, (6) initial displacement greater than 20mm, (7) non-anatomical reduction, (8) postoperative incongruence of the acetabulum roof, and (9) use of the extended iliofemoral approach.^{2,3}

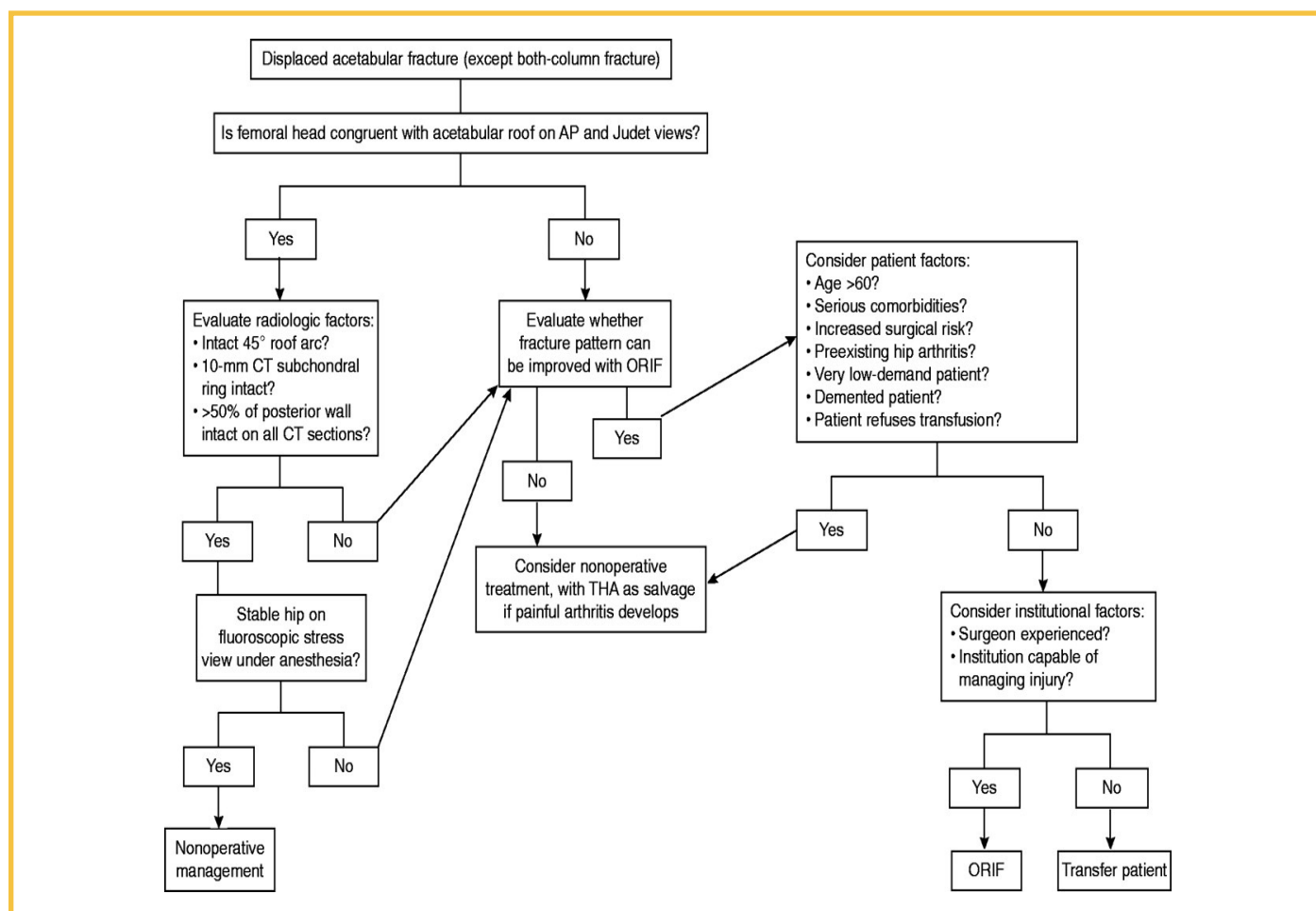

Figure 12. Algorithms in choosing optimal management for patients¹⁷

Patients with acetabulum fractures who are older have worse results than those who are younger. The elderly may require a variety of treatments, including non-operative, percutaneous methods, and ORIF with or without total hip replacement (THR). Although the percutaneous approach has a shorter operating time and less blood loss, it also has the potential of necessitating a second surgery. Internal Open Reduction Fixation is a technically difficult procedure, and even young patients may have poor outcomes. ORIF + THR necessitates a longer procedure with more blood loss, but the results may be better if the fractures are assessed individually.^{2,4,19}

Because of the high number of revisions seen after ORIF of acetabulum fractures after months or years, arthroplasty is increasingly

being evaluated as an alternative to secondary total hip replacement (THR), particularly in the elderly. Initial surgery may have resulted in scar tissue, heterotopic ossifications, soft tissue or bone abnormalities, avascularity, and the likelihood of concealed infection, making arthroplasty difficult. Aseptic loosening following cup insertion remains the most difficult perioperative hurdle in executing acute THR.

The effects of THR on acetabulum fractures are still being debated. Individual solutions can give excellent outcomes, therefore a full understanding of the fracture pattern, a clear assessment of the patient's risk and prognosis, and the proper choice of the implant are all prerequisites for providing satisfactory outcomes in the elderly.^{3,4}

Involvement of quadrilateral plate fractures in acetabular fracture

The quadrilateral plate is the acetabulum's thin medial wall, which fractures with less force than the acetabulum's superior weight-bearing zone. Central fracture dislocation of the hip with medial migration of the quadrilateral plate is common in patients with both column, transverse, T-shaped, and anterior column-posterior hemitransverse fractures. An incongruent hip and a bad outcome will occur if the medial wall's buttressing role is not adequately restored and central displacement is reduced. Conservative treatment of quadrilateral plate acetabular fractures resulted in poor results, a higher risk of pin-track infection, and a rapid progression of post-traumatic degenerative disease.²³

Intrapelvic plate

Fractures of the quadrilateral surface, particularly those involving the anterior column, anterior column posterior hemi transverse, or linked both column fracture patterns, are common in the elderly. In traditional extrapelvic fixation, a reconstruction plate is implanted at the pelvic brim with screws angled caudally to capture the posterior column of the fracture fragment. Quadrilateral fractures, on the other hand, are more difficult to treat because they are close to the articular surface of the hip joint, are located in the true pelvis, and have a paucity of bone stock, especially in older patients with osteoporosis or osteopenia.

The intrapelvic plate is a pre-contoured plate that mimics the anatomy of the medial wall of the pelvis below the pelvic brim to help buttress the fracture. Despite being more invasive, requiring additional dissection, and lasting longer, the addition of an intrapelvic

plate in addition to extrapelvic plating increases the force required for clinical failure and increases the biomechanical strength of the joints, especially in geriatric patients, according to a cadaveric study by Gillispie et al.²⁴

In their analysis using infra-pectineal plating, Qureshi et al. demonstrated that infra-pectineal plating provides rigid attachment and applies the plate in the same plane as the displacement. The results of a displaced quadrilateral plate fracture in 21 osteoporosis patients over the age of 60 were published in 2011 by Laflamme et al.

Using a modified stoppa strategy, they used an infra-pectineal plating procedure. Anatomical reduction (less than 1mm) was achieved in 52.4 percent of cases, imperfect (1-3mm) in 38.1 percent, and poor (greater than 3mm) in 9.5 percent, with a functional outcome ranging from good to very good in 70.6 percent of cases. Even in poor reductions, plating in osteoporotic fractures yields a favorable functional and radiological outcome, as long as the femoral head stays concentric with the superior dome, according to this study.^{25,26}

Kistler et al. compared 35 pelvic models with transverse transtectal fractures treated with five different fixation instruments (anterior column plate + posterior column lag screw, posterior column plate + anterior column lag screw, anterior and posterior column lag screws only, infrapectineal plate + anterior column plate, and suprapectineal plate only) in a study published in 2014. The maximum load to failure was proven by the quadrilateral surface buttress plates on the anterior and posterior columns, which used the infrapectineal plate. Figure 13 illustrates the use of an intrapelvic plate²⁷

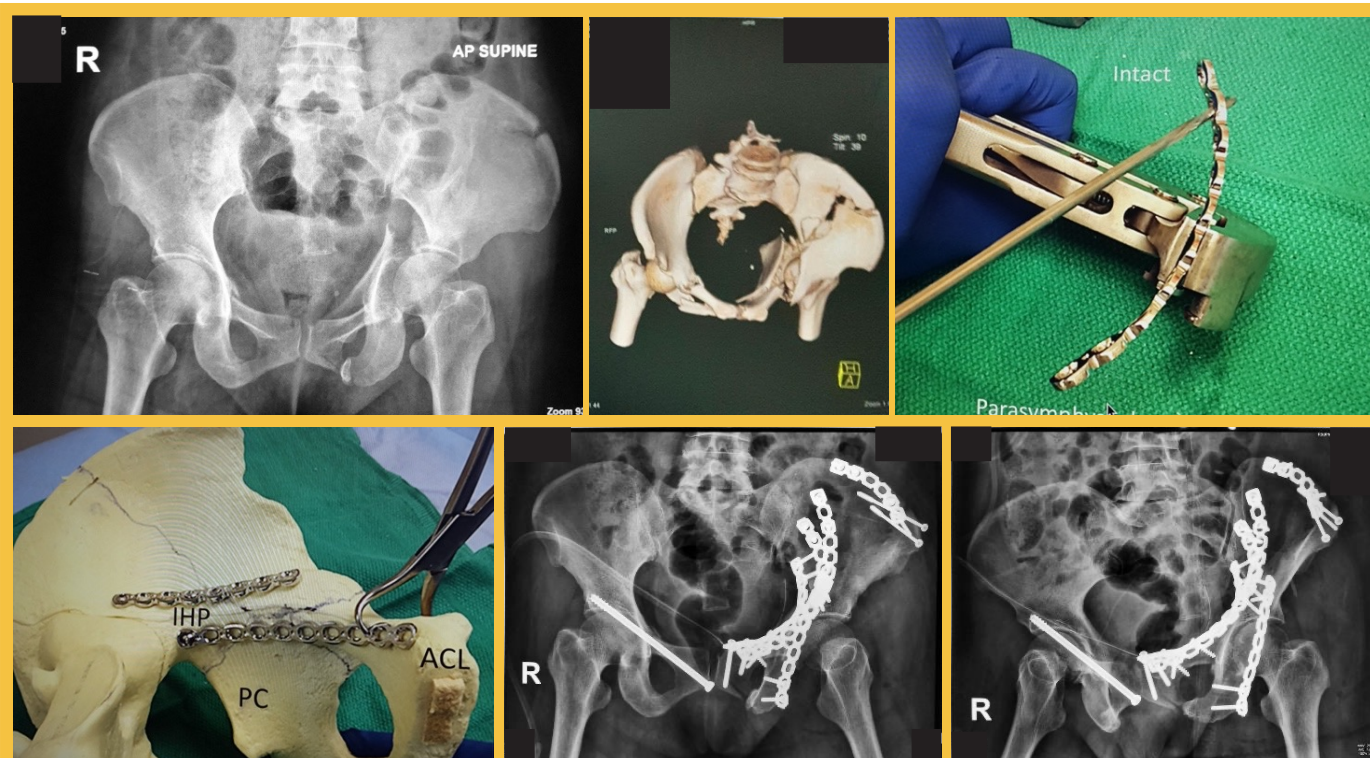

Figure 13. Female 54 years old hit by a motorbike from the left side. If we focus on her left hemi-pelvic, she experienced acetabular fracture Judet Letournel associated both column. After couple days of traction using 8 kg weight, her left pelvic was underwent ORIF iliac wing, ORIF using intrapelvic plate, ORIF left pubic, and ORIF posterior column.

Quadrilateral hook plate / spring plate

A hooked spring plate can be used to stabilize thin and small articular surface fragments, such as those found in acetabulum posterior wall fractures.²⁸ For this procedure, Mast et al. used a three-hole one-third tubular plate

bent at 90° to the flattened plate. Placing the plate over a concavity or bending the plate into a tiny concavity as viewed from the bone surface and screwing the plate into the bone through the holes can create a spring action that drives the pongs into the underlying shales of bone.²⁹

In between plating procedures for quadrilateral plate fractures, spring plates bent across the pelvic brim can be used to maintain the medial wall. T-shaped, H-shaped, one-third tubular, and rebuilding can all be employed in this case.³⁰ Contouring plates to provide enough medial buttress to all individuals, on the other hand,

may be difficult. Failure frequently results in non-union and the requirement for future arthroplasty. The usage of a pelvic brim plate with periarticular screws and an H-plate spring plate was found to offer no biomechanical advantages over the pelvic brim plate alone. Figure 14 shows an example quadrilateral hook spring plate.²³

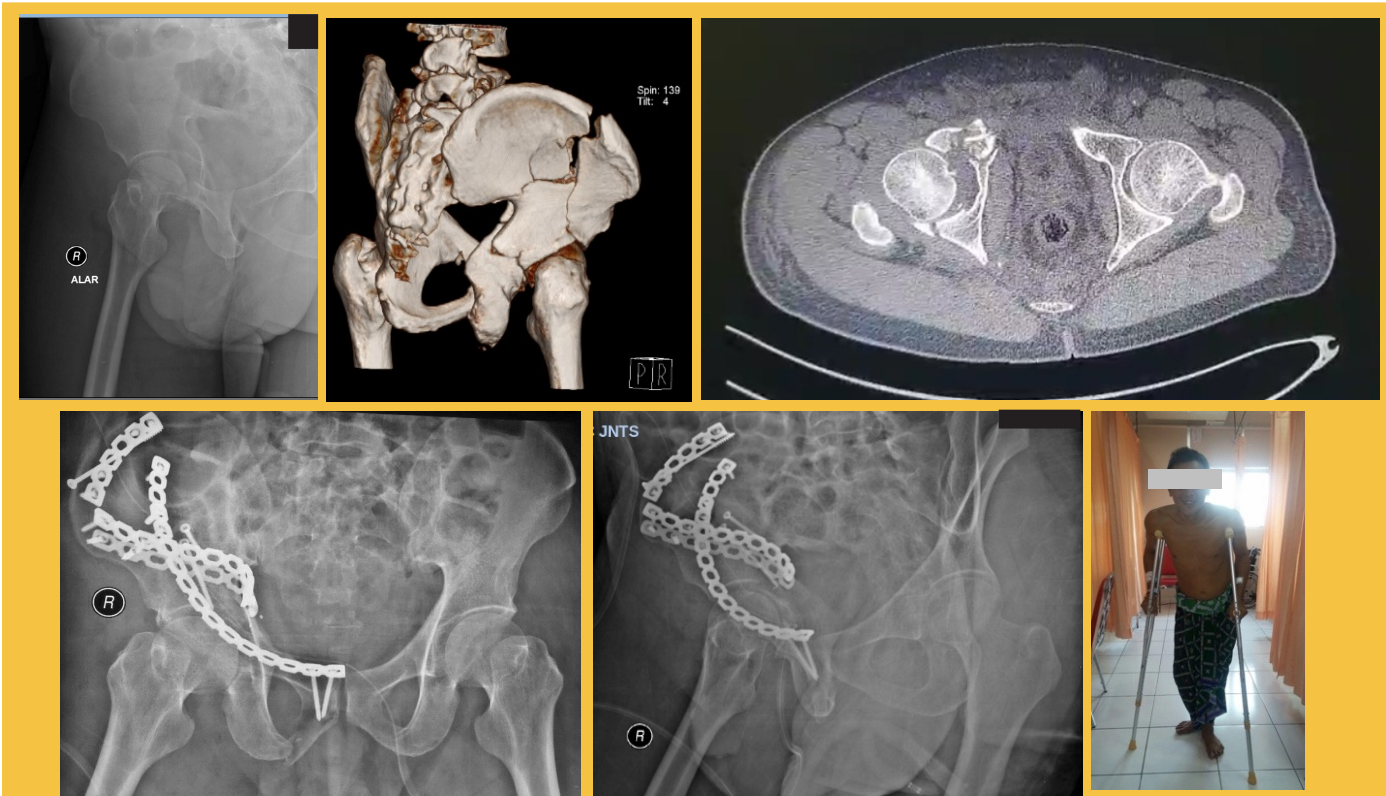

Figure 14. Male, 59 years old stuck in the middle of the railway and struck by a train from behind. He experienced closed fracture of pelvic Marvin-Tile type A2 consist of associated type anterior both column right acetabular fracture with right superior and inferior pubic fracture and right iliac wing fracture. After 1 week skin traction, she underwent Pelvic Open Reduction and Internal Fixation (ORIF) , percutaneous posterior column screw fixation, and ORIF right acetabulum using quadrilateral hook buttress plate

According to the findings of many studies, the intrapelvic plate gives stronger biomechanical stability to the QS fragment³¹,

while the results are still unclear and further research is needed to directly compare the two.

Surgical Approach

One of the most significant components of acetabulum surgery preoperative planning is the selection of the optimal surgical technique. The fracture type, the period between injury and operative intervention, and the amount and location of maximal fracture displacement are the most important factors in the decision-making process.

In most cases, a single surgical method is used in the hopes of completing the fracture reduction and fixation in one go.

The surgical approaches to the acetabulum are those described by Letournel and Judet: The Kocher-Langebeck, The ilioinguinal, the iliofemoral and the extended iliofemoral, and specific details are described in Table 2.²¹ Alternative procedures, on the other hand, have been presented that could provide significant benefits over current methods. The modified Gibson approach, the trochanteric flip osteotomy, the modified Stoppa approach, and the simultaneous use of the standard and posterior approaches are among them.^{19,21,32}

Table 2. Choice of surgical approach for each fracture pattern¹⁷

| Fracture type | approach |
|---------------------------------------|--|
| - Elementary | |
| - Posterior wall | - Kocher langenbeck |
| - Posterior column | - Kocher langenbeck |
| - Anterior wall | - Ilioinguinal or iliofemoral |
| - Anterior column | - Ilioinguinal or iliofemoral |
| - Transverse | - Kocher-langenbeck or ilioinguinal |
| infratectal/juxtatectal | - Extended ilio femoral or kocher langenbeck |
| - Transverse transtectal | - Kocher langenbeck |
| Associated | - Ilioinguinal |
| - Posterior column + wall | - Kocher langenbeck |
| - Anterior + posterior hemitransverse | - Extended iliofemoral or kocher langenbeck |
| - Transverse | - Kocher langenbeck or combined |
| infratectal/juxtatectal + | - Extended iliofemoral or combined |
| posterior wall | - Ilioinguinal or extended iliofemoral or combined |
| - Transverse transtectal + | |
| posterior wall | |
| - T-shaped | |
| infratectal/juxtatectal | |
| - T-shaped transtectal | |
| - Both column | |

The ilioinguinal technique for anterior column or T-shaped or bicolmn fractures with minimal comminution in the posterior column, as well as the Kocher-Langebeck route for posterior column injuries, are the most widely used standard approaches.

Alternative ways to treating anterior wall, anterior column, transverse, T-shaped, anterior column/wall, and posterior hemitransverses, as well as both column fractures, are gaining popularity. The trochanteric flip osteotomy is a variant of the Kocher-Langebeck method that is utilized to gain more anterosuperior exposure and facilitate femoral head dislocation during surgery. Femoral head posterior wall acetabulum fractures, posterior wall and column fractures, as well as t-shaped and transverse fracture patterns, are all indications for this method.

The Modified Gibson technique differs from the Kocher-Langebeck approach in that it has a straight skin incision, making it visually pleasing and allowing it to be used with a trochanteric flip osteotomy. The anterior ilioinguinal or iliofemoral approach can be paired with the posterior iliofemoral approach and executed sequentially.^{18,19}

Post-Operative Care

The goals of postoperative care are to maximize the patient's function, allow an early return to function, and detect and address issues rapidly. One of the most critical components of postoperative treatment is pain control, which is best achieved with a continuous opiates epidural infusion. DVT prevention is critical, particularly in high-risk patients. Starting at 6–12 weeks, the patient should be actively mobilized.²

To avoid heterotopic ossification, indomethacin is commonly prescribed at a dose of 25 mg three times per day for six weeks¹⁷. Heterotopic ossification is a common consequence following acetabulum fracture surgery, occurring in 7% of cases. The surgical method chosen has been demonstrated to influence the chance of ectopic bone formation.^{8,9} According to a recent study, race is linked to varying rates of severe heterotopic ossification, with African Americans experiencing greater rates than Caucasians.³³

The use of extended mechanical breathing may result in severe heterotopic ossification, necessitating the administration of indomethacin.³⁴

Postoperative radiographs should include anteroposterior and oblique views. Patients are examined at two weeks after discharge for wound inspection and suture removal, then at six weeks, three months, one year, and once a year. At these visits, radiographs in the AP and oblique views should be obtained to examine the maintenance of reduction and fracture healing, as well as the possibility of posttraumatic arthritis. Patients are expected to resume ordinary activities six months after surgery and rigorous activity one year later, but this varies by person.¹⁷

Expected Outcome and Complication

In the literature, the outcomes of ORIF for acetabulum fractures vary. Certain types of injuries seem to respond better to surgery than others. Both types of column fractures are difficult to treat due to their complexity. However, they do have a better outcome than any other type of fracture. Every treatment option for acetabulum fractures may result in complications. Post-traumatic arthritis is the most common consequence after an acetabulum fracture. The effectiveness of fracture reduction appears to be the most important factor in determining the likelihood of late traumatic arthritis. Wear of the femoral head against a malreduced fracture is the most prevalent cause, and osteonecrosis is a common complication¹⁷.

The most common consequence of operatively treated fractures is acetabulum fracture infection. An open fracture and local soft tissue injuries such as Morrel-Lavale lesions, as well as abdominal and urological injuries, increase the risk of infection. Infection management is similar to that of other anatomic locations, with culture and antibiotics administered as soon as possible.²⁰

Iatrogenic nerve injury is a rare complication of acetabulum fracture therapy, although it is a serious problem. The posterior and extended surgical methods, which include direct exposure and retraction of the sciatic nerve,

are the most typically associated with these injuries. Management of sciatic nerve damage is expectant and the prognosis for functional recovery is variable.¹⁹

Other acetabulum fracture consequences include venous thromboembolism, which should be treated with a thromboprophylaxis regimen, as previously mentioned. Heterotopic ossification is another acetabulum fracture complication that occurs in up to 90% of cases after surgical treatment.^{17,21}

References

1. Rinne PP, Laitinen MK, Huttunen T, Kannus P, Mattila VM. The incidence and trauma mechanisms of acetabular fractures: a nationwide study in Finland between 1997 and 2014. *Injury*. 2017 Oct;48(10):2157–61.
2. Daurka JS, Pastides PS, Lewis A, Rickman M, Bircher MD. Acetabular fractures in patients aged > 55 years: a systematic review of the literature. *Bone Jt J*. 2014;96 B(2):157–63.
3. Hanschen M, Pesch S, Huber-Wagner S, Biberthaler P. Management of acetabular fractures in the geriatric patient. *Sicot-J*. 2017;3.
4. Grotz MRW, Allami MK, Harwood P, Pape HC, Krettek C, Giannoudis P V. Open pelvic fractures: epidemiology, current concepts of management and outcome. *Injury*. 2005 Jan;36(1):1–13.
5. Krebs V, Incavo SJ, Shields WH. The anatomy of the acetabulum: what is normal? *Clin Orthop Relat Res*. 2009;467(4):868–75.
6. Philippon MJ, Michalski MP, Campbell KJ, Goldsmith MT, Devitt BM, Wijdicks CA, et al. An anatomical study of the acetabulum with clinical applications to hip arthroscopy. *J Bone Joint Surg Am*. 2014 Oct;96(20):1673–82.
7. Saterbak AM, Marsh JL, Turbett T, Brandser E. Acetabular fractures classification of Letournel and Judet—a systematic approach. *Iowa Orthop J*. 1995;15(lc):184–96.
8. Ly T V., Stover MD, Sims SH, Reilly MC. The use of an algorithm for classifying acetabular fractures: a role for resident education? *Clin Orthop Relat Res*. 2011;469(8):2371–6.
9. Lenarz CJ, Moed BR. Atypical anterior wall fracture of the acetabulum: Ccase series of anterior acetabular rim fracture without involvement of the pelvic brim. *J Orthop Trauma*. 2007;21(8):515–22.
10. Lawrence DA, Menn K, Baumgaertner M, Haims AH. Acetabular fractures: Anatomic and clinical considerations. *Am J Roentgenol*. 2013;201(3):425–36.
11. Li H, Yang H, Wang D, Xu Y, Min J, Xu X, et al. Fractures of the posterior wall of the acetabulum: treatment using internal fixation of two parallel reconstruction plates. *Injury*. 2014;45(4):709–14.
12. Letournel M, Judet R, Elson R. Fractures of the Acetabulum. Berlin; New York: Springer-Verlag; 1993.
13. Li X, Tang T, Sun J. Results after surgical treatment of transtectal transverse acetabular fractures. *Orthop Surg*. 2010;2(1):7–13.
14. Hammad AS, El-khadrawe TA, Waly AH, Abu-sheasha GA. The efficacy of posterior plating and anterior column screw fixation in the management of T-shaped acetabular fractures - CART analysis of prospective cohort study. *Injury* [Internet]. 2017;(2016):1–7. Available from: <http://dx.doi.org/10.1016/j.injury.2017.01.024>
15. Tannast M, Najibi S, Matta JM. Two to twenty-year survivorship of the hip in 810 patients with operatively treated acetabular fractures. *J Bone Joint Surg Am*. 2012 Sep;94(17):1559–67.
16. Hu T, Xu H, Jiang C, Ren G, An Z. Treatment of transverse with or without posterior wall fractures of acetabulum using a modified Smith-Petersen combined with Kocher-Langenbeck approach. *????2017;2765–74*.
17. Court-Brown CM, Heckman JD, McQueen MM, Ricci WM, Tornetta P, McKee MD. Rockwood and Green's fractures in adults. *????2015*.
18. Hutt JRB, Ortega-Briones A, Daurka JS, Bircher MD, Rickman MS. The ongoing

- relevance of acetabular fracture classification. *Bone Joint J.* 2015 Aug;97-B(8):1139–43.
19. Shazar N, Eshed I, Ackshota N, HersHKovich O, Khazanov A, Herman A. Comparison of acetabular fracture reduction quality by the ilioinguinal or the anterior intrapelvic (modified Rives-Stoppa) surgical approaches. *J Orthop Trauma.* 2014 Jun;28(6):313–9.
20. Dakin GJ, Eberhardt AW, Alonso JE, Stannard JP, Mann KA. Acetabular fracture patterns: associations with motor vehicle crash information. *J Trauma.* 1999 Dec;47(6):1063–71.
21. Letournel E, Judet R. Fractures of the Acetabulum 2nd edition. Angewandte Chemie International Edition, 6(11), 951–952. Berlin: Springer; 1993.
22. Alton TB, Gee AO. Classifications in brief: Letournel classification for acetabular fractures. *Clin Orthop Relat Res.* 2014;472(1):35–8.
23. White G, Kanakaris NK, Faour O, Valverde JA, Martin MA, Giannoudis P V. Quadrilateral plate fractures of the acetabulum: an update. *Injury* [Internet]. 2013;44(2):159–67. Available from: <http://dx.doi.org/10.1016/j.injury.2012.10.010>
24. Gillispie GJ, Babcock SN, McNamara KP, Dimoff ME, Aneja A, Brown PJ, et al. Biomechanical comparison of intrapelvic and extrapelvic fixation for acetabular fractures involving the quadrilateral plate. *J Orthop Trauma.* 2017;31(11):570–6.
25. Qureshi AA, Archdeacon MT, Jenkins MA, Infante A, DiPasquale T, Bolhofner BR. Intrapectineal plating for acetabular fractures: a technical adjunct to internal fixation. *J Orthop Trauma.* 2004;18(3):175–8.
26. Laflamme GY, Hebert-Davies J, Rouleau D, Benoit B, Leduc S. Internal fixation of osteopenic acetabular fractures involving the quadrilateral plate. *Injury.* 2011 Oct;42(10):1130–4.
27. Kistler BJ, Smithson IR, Cooper SA, Cox JL, Nayak AN, Santoni BG, et al. Are quadrilateral surface buttress plates comparable to traditional forms of transverse acetabular fracture fixation? *Clin Orthop Relat Res.* 2014;472(11):3353–61.
28. Suzuki T, Smith WR, Mauffrey C, Morgan SJ. Safe surgical technique for associated acetabular fractures. *Patient Saf Surg* [Internet]. 2013;7(1):1. Available from: Patient Safety in Surgery.
29. Li H, Yang H, Wang D, Xu Y, Min J, Xu X, et al. Fractures of the posterior wall of the acetabulum: treatment using internal fixation of two parallel reconstruction plates. *Injury.* 2014 Apr;45(4):709–14.
30. Tzioupis CC, Pizanis A, Tosounidis G, Burkhardt M, Pohlemann T. Different stabilisation techniques for typical acetabular fractures in the elderly: a biomechanical assessment. *Injury* [Internet]. 2010;41(4):405–10. Available from: <http://dx.doi.org/10.1016/j.injury.2009.12.001>
31. Sen RK, Tripathy SK, Aggarwal S, Goyal T, Mahapatra SK. Comminuted quadrilateral plate fracture fixation through the iliofemoral approach. *Injury* [Internet]. 2013;44(2):266–73. Available from: <http://dx.doi.org/10.1016/j.injury.2012.11.002>
32. Khoury A, Weill Y, Mosheiff R. The Stoppa approach for acetabular fracture. *Oper Orthop Traumatol.* 2012 Sep;24(4–5):439–48.
33. Slone HS, Walton ZJ, Daly CA, Chapin RW, Barfield WR, Leddy LR, et al. The impact of race on the development of severe heterotopic ossification following acetabular fracture surgery. *Injury.* 2015;46(6):1069–73.
34. Firoozabadi R, O'Mara TJ, Swenson A, Agel J, Beck JD, Routt M. Risk factors for the development of heterotopic ossification after acetabular fracture fixation. *Clin Orthop Relat Res.* 2014;472(11):3383–8.